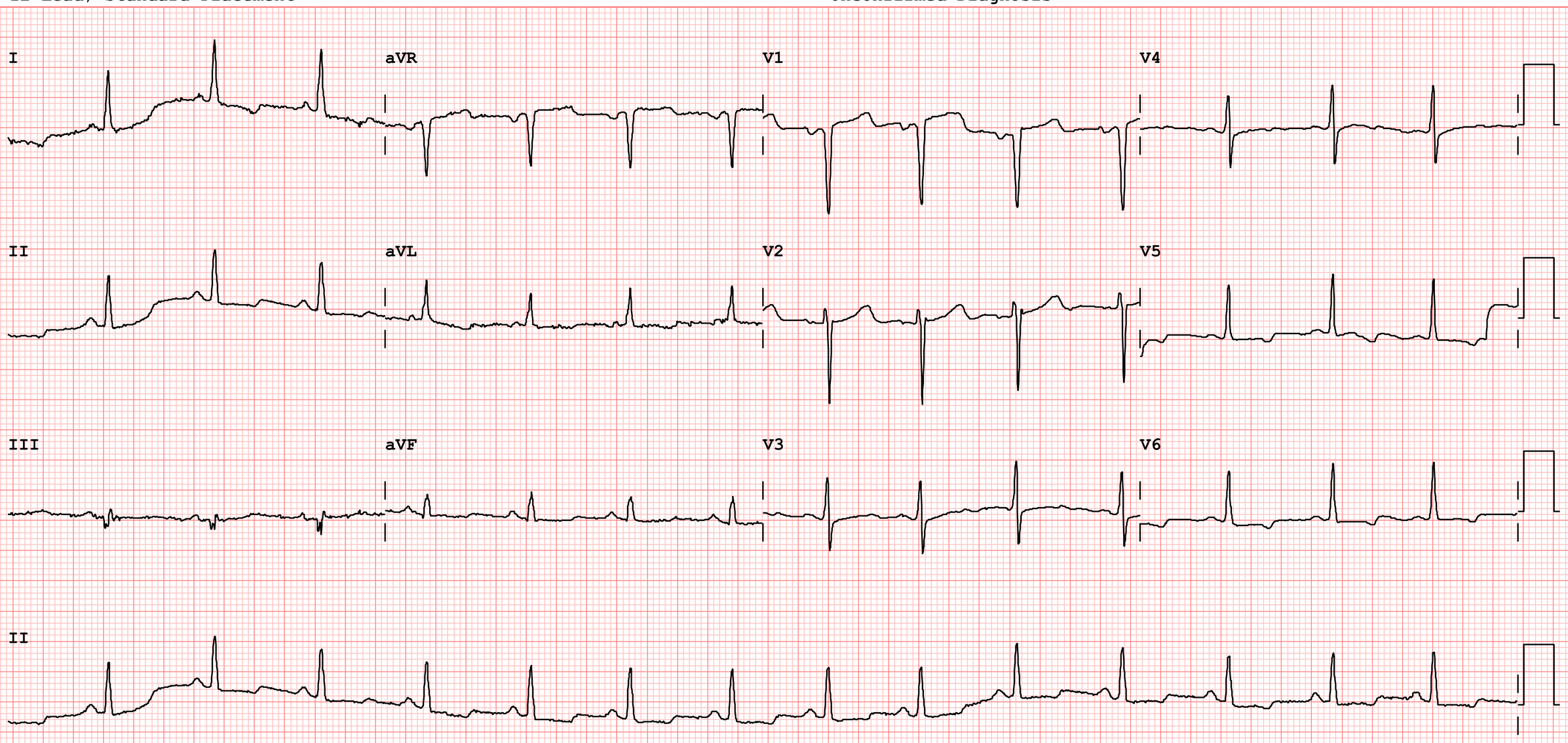
ALABOTHULA SAROJANA 11/01/2024 11:51:34

70 Years Female SRINIVASA HEART CENTRE,HNK,WGL.

Rate	89	. SINUS RHYTHM.....normal P axis, V-rate 50- 99
RR	674	. REPOL ABNRM SUGGESTS ISCHEMIA, LATERAL LEADS.....ST dep, T neg, I aVL V5 V6
PR	132	. BASELINE WANDER IN LEAD(S) V5,V6
QRSD	82	
QT	359	
QTcB	437	
QTcF	409	
--AXIS--		
P	52	
QRS	24	
T	170	

- ABNORMAL ECG -

12 Lead; Standard Placement Unconfirmed Diagnosis



Device: Speed: 25 mm/sec Limb: 10 mm/mV Chest: 10.0 mm/mV F 60~ 0.15-150 Hz 100B CL P?